

## IMAGES IN CLINICAL MEDICINE

Lindsey R. Baden, M.D., *Editor*

## Ear Replantation



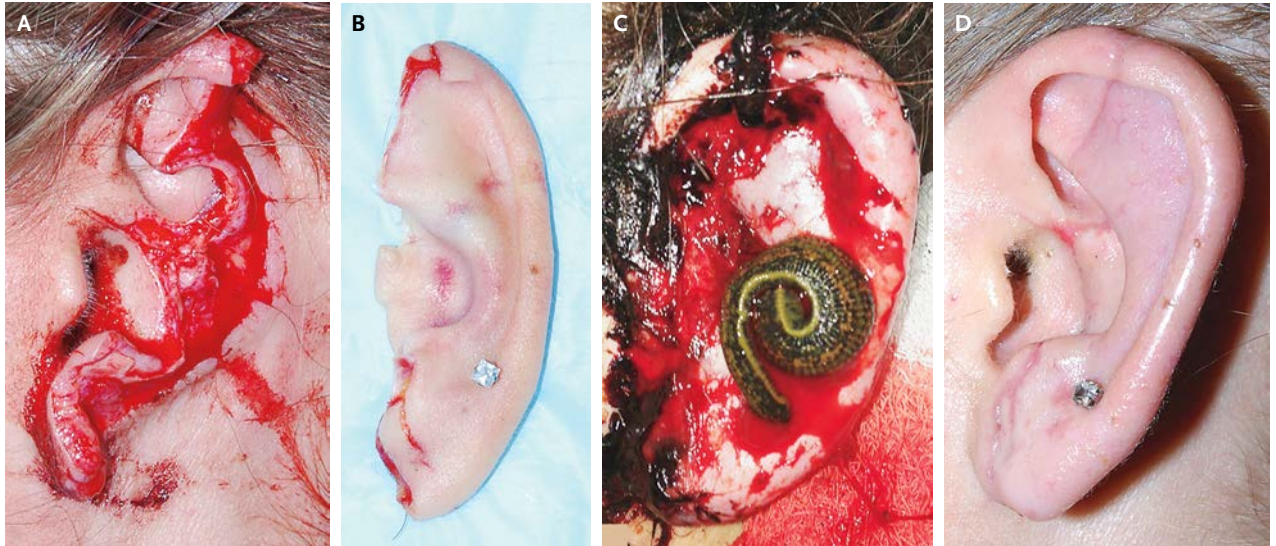

A 19-YEAR-OLD WOMAN PRESENTED WITH AMPUTATION OF HER LEFT EAR by a pit bull (Panels A and B). The patient's tetanus vaccination and the dog's rabies vaccination were up to date. The ear was débrided and replanted by microvascular anastomosis of a 0.3-mm branch of the posterior auricular artery. Since no suitable veins were found, medicinal leeches (*Hirudo medicinalis*) provided venous drainage for 17 days (Panel C). Ciprofloxacin was administered as prophylaxis against *Aeromonas hydrophila* bacteria, which are found in a leech's digestive tract. Aspirin and heparin, followed by enoxaparin, were administered to prevent thrombosis. The patient recovered without complications. The ear did not lose viability, and 24 days postoperatively, a normal appearance had been restored (Panel D); 4 months postoperatively, the result was stable and the normal appearance was maintained. Although advances have been made in bioengineering and allogeneic transplantation of facial structures, replantation of a patient's own tissue is ideal when possible.

DOI: 10.1056/NEJMicm1310815

Copyright © 2014 Massachusetts Medical Society.

Stephen R. Sullivan, M.D., M.P.H.  
Helena O. Taylor, M.D., Ph.D.Rhode Island Hospital  
Providence, RI  
stephen.sullivan@brown.edu