IMAGES IN CLINICAL MEDICINE

Anaphylaxis Associated with Blue Dye

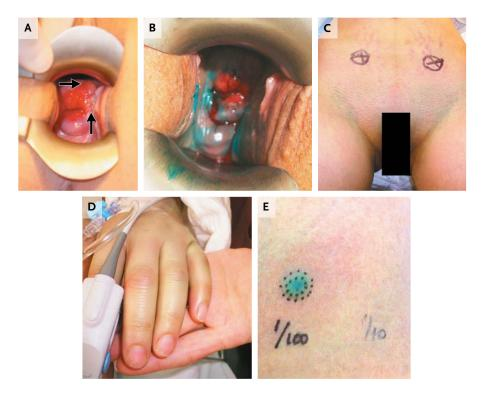

Antonio Gil-Moreno, M.D., Ph.D. Assumpcio Perez-Benavente, M.D.

Hospital Vall d'Hebron Barcelona, Spain 33-YEAR-OLD WOMAN WAS ADMITTED TO THE HOSPITAL FOR SURGERY for early squamous-cell cervical cancer (stage IB1, with a tumor <2 cm in diameter; Panel A, arrows). Magnetic resonance imaging showed neither lymphadenopathy nor paracervical involvement. The patient was taken to the operating room for radical trachelectomy and sentinel-node and pelvic lymphadenectomy. After receiving 4 ml of technetium-99m and blue dye for detection of the sentinel node (Panel B), she became cyanotic and hypotensive, with accompanying swelling of the glottis, facial and acral edema, and rash (Panels C and D). Anaphylaxis was suspected, and the patient was treated with vasoactive drugs and glucocorticoids and underwent mechanical ventilation. Her level of serum tryptase, a marker of anaphylaxis, was 11.9 μ g per liter (reference range, <10 μ g per liter). Surgery was deferred, and the patient was transferred to the intensive care unit, where she recovered. A skin test for allergy to the dye was positive at dilutions of 1:10 and 1:100 (Panel E). The patient eventually underwent successful robot-assisted surgery and remains free of disease 12 months later.

DOI: 10.1056/NEJMicm1112719 Copyright © 2012 Massachusetts Medical Society.

N ENGLJ MED 367;21 NEJM.ORG NOVEMBER 22, 2012

The New England Journal of Medicine

Downloaded from nejm.org by NICOLETTA TORTOLONE on November 22, 2012. For personal use only. No other uses without permission.

Copyright © 2012 Massachusetts Medical Society. All rights reserved.